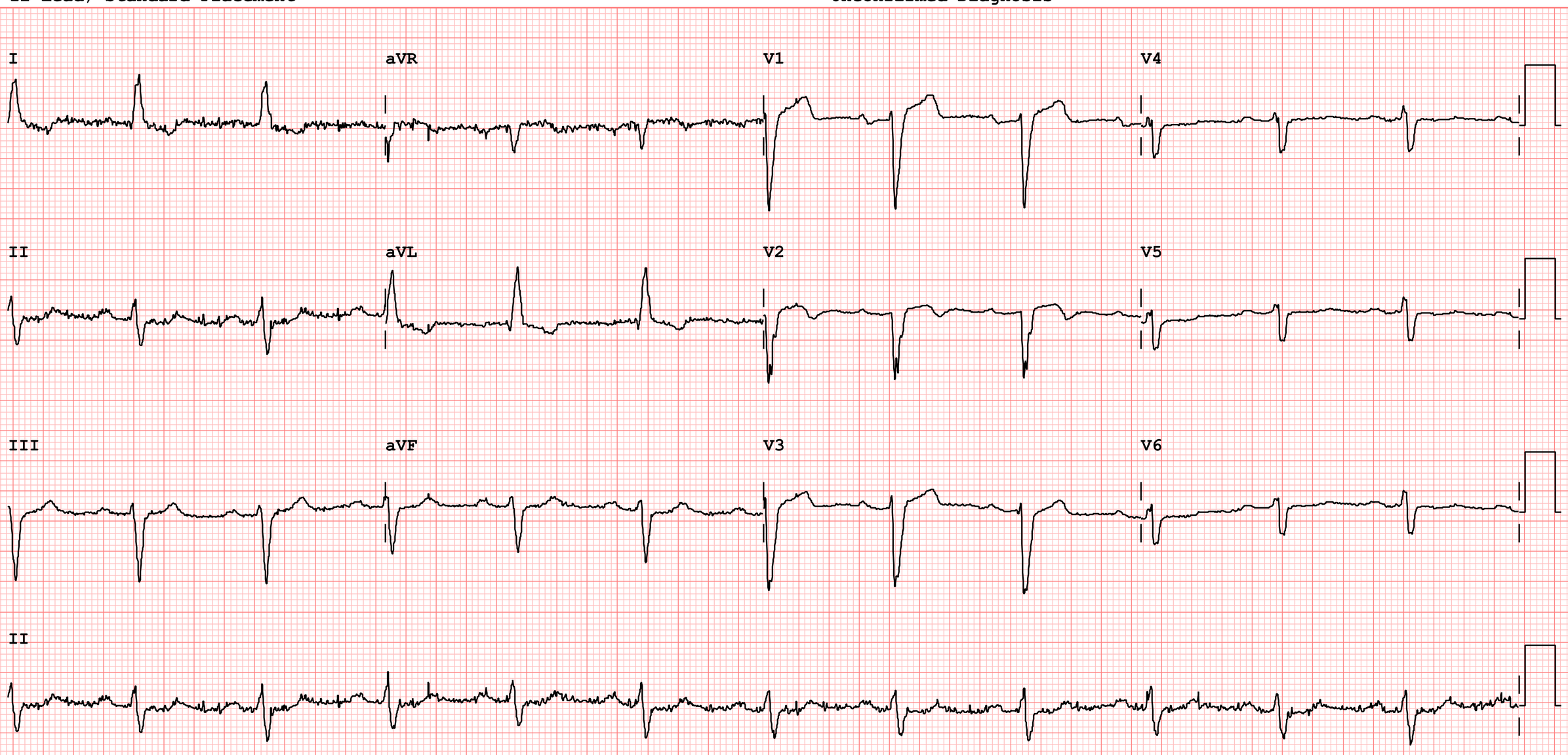
T S KUMAR 23/10/2021 11:02:45

73 Years Male SRINIVASA HEART CENTRE,HNK,WGL.

Rate	71	. SINUS RHYTHM	normal P axis, V-rate 50- 99
RR	845	. BORDERLINE PROLONGED PR INTERVAL	PR >212, V-rate 50- 90
PR	221	. PROBABLE LEFT ATRIAL ENLARGEMENT	P >50mS, <-0.10mV V1
QRSD	115	. INCOMPLETE LEFT BUNDLE BRANCH BLOCK	QRSd>110mS, terminal axis(-90,-1)
QT	366	. BORDERLINE ST ELEVATION, ANTERIOR LEADS	ST >0.15mV in V1-V4
QTcB	398		
QTcF	387		
--AXIS--			
P	78		
QRS	-43		
T	124		

- ABNORMAL ECG -

12 Lead; Standard Placement Unconfirmed Diagnosis



Device: Speed: 25 mm/sec Limb: 10 mm/mV Chest: 10.0 mm/mV F 60~ 0.15-150 Hz 100B CL P?